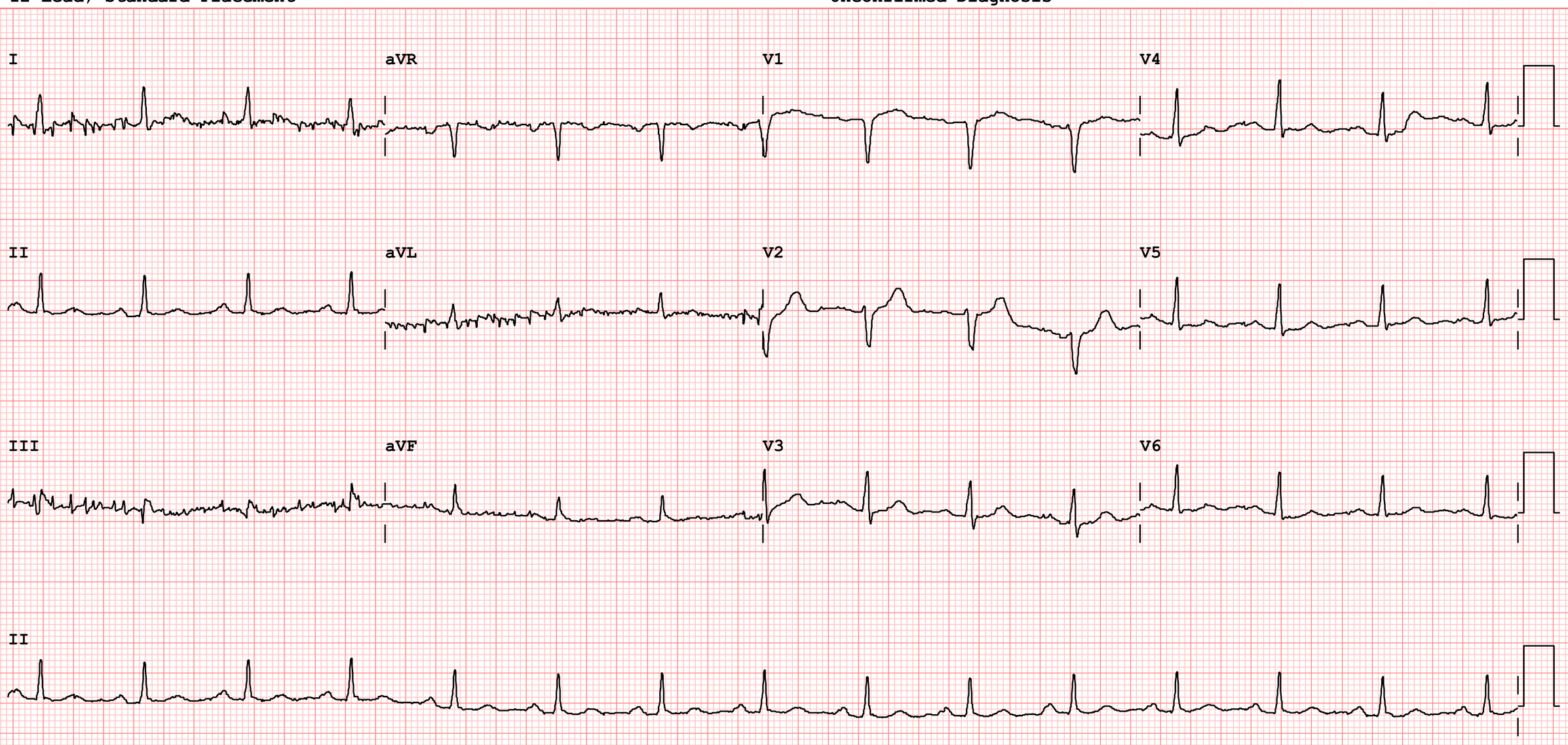
JORIKA KUMARASWAMY 12/03/2024 10:32:25

60 Years Male SRINIVASA HEART CENTRE,HNK,WGL.

Rate	88	. SINUS RHYTHM	normal P axis, V-rate 50- 99
RR	682	. LOW VOLTAGE, PRECORDIAL LEADS	precordial leads <1.0mV
PR	182	. BORDERLINE T ABNORMALITIES, INFERIOR LEADS	T flat/neg, II III aVF
QRSD	83		
QT	335		
QTcB	406		
QTcF	381		
--AXIS--			
P	58		
QRS	42		
T	24		

- BORDERLINE ECG -

12 Lead; Standard Placement Unconfirmed Diagnosis



Device: Speed: 25 mm/sec Limb: 10 mm/mV Chest: 10.0 mm/mV F 60~ 0.15-150 Hz 100B CL P?